

Case Report

Adenocarcinoma of Urethra Presenting Metastasis to Eyes: a Case Report

Rafael Bandeira Lages;¹ Rodrigo Beserra Sousa;¹ Marília Buenos Aires Cabral Tavares, MD;² Lina Gomes dos Santos, MD, MSc;¹ Rodrigo José de Vasconcelos Valença, MD;³ Sabas Carlos Vieira, MD, PhD¹

1-Universidade Federal do Piauí (UFPI), Teresina, Brazil.

2-Hospital Universitário Walter Cantídio, Universidade Federal do Ceará (UFC), Fortaleza, Brazil.

3-Hospital São Marcos (HSM), Teresina, Brazil

Abstract

Introduction: Primary urethral carcinoma is extremely rare, accounting for less than 1% of all female genitourinary tract cancers. To the best of our knowledge, this patient is the first reported case of primary urethral carcinoma presenting metastasis to eyes. The diagnosis of metastasis involving the choroids should be suspected in patient with history of carcinoma and a decreased visual acuity or any other visual symptom. **Case presentation:** A 43-year-old woman underwent a total hysterectomy, cystectomy and bilateral pelvic lymphadenectomy due a primary adenocarcinoma of the proximal urethra. Adjuvant pelvic radiotherapy and six cycles of chemotherapy using cisplatin were performed. The patient made follow-up with no evidence of oncologic disease. However, nine months later, the patient reported visual alterations. Ophthalmoscopic examination showed choroid lesions in both eyes that were compatible with metastatic choroids tumor and nuclear magnetic resonance suggested bilateral retinal metastasis and left meningioma parasagittal in parietal region. She was undergoing a new palliative chemotherapy, but the disease developed and there were metastasis to bone four months later. The patient died fourteen months after the surgery.

Keywords: Urethra. Neoplasm Metastasis. Adenocarcinoma. Eyes.

Introduction

Primary urethral carcinoma is extremely rare and occurs more commonly in women accounting for less than 1% of all female genito urinary tract cancers.¹ Most of these tumors arise from squamous or transitional cells and only 10% are adenocarcinomas.²

The clinical stage and the location of the lesion determine clinical management. Tumors placed at distal urethra may be diagnosed when relatively small because of their tendency to cause bleeding, presenting cure rates in the range of 70% to 90%. Proximal urethral tumors may become large before symptoms occur. Small lesions in the distal urethra are treated with surgery or radiotherapy. Larger lesions need combinations of

extensive surgery, radiotherapy and chemotherapy.^{1,3-6} However, due its rarity, there is no large scale experience on which to base treatment recommendations. The majority of the studies represent single case reports and reviews of the literature.²

Most tumors associated with regional lymph node metastases or distant metastases are incurable.⁵ The main sites of distant metastases are the lungs, liver, bone and brains.¹ To the best of our knowledge, this patient is the first reported case of primary urethral carcinoma presenting metastasis to eyes.

Correspondence

Rafael Bandeira Lages

Rua Monsenhor Melo, 311

64053220 Teresina, Brazil

Phone: +55 86 32310224

E-mail: rafaelblages@gmail.com

Case Presentation

A 43-year-old woman presented with urinary incontinence and subsequently developed urinary retention. Biopsy of ulcerated lesion in proximal urethra revealed adenocarcinoma. She underwent a total hysterectomy, cystectomy and bilateral pelvic lymphadenectomy. The urinary tract reconstruction was performed by bilateral cutaneous ureteroenterostomy technique (Bricker surgery). The tumor was measured 2,0 x 2,0 x 2,0 cm in size. Histopatological study showed vascular, lymphatic and perineural invasion. Vaginal cuff presented compromised margins and two of twenty four dissected lymph nodes presented metastasis. The immunohistochemical showed expression of Cytokeratin 7 (CK 7), suggesting adenocarcinoma moderately differentiated. Adjuvant pelvic radiotherapy and six cycles of chemotherapy using cisplatin were performed.

The patient made follow-up with no evidence of oncologic disease. However, nine months later, the patient reported visual alterations. Ophthalmoscopic examination showed choroid lesions in both eyes that were compatible with metastatic choroids tumor (Figure 1). Nuclear magnetic resonance suggested bilateral retinal metastasis and left meningioma parasagittal in parietal region. The patient presented visual acuity quite decreased and she was undergoing a new paliative chemotherapy cycle (gemcitabine and cisplatin). There was not successful response. The disease developed and there were metastasis to skull, hip, ribs and sternum four months later. Paliative radiotherapy was performed, but the patient died one month later.

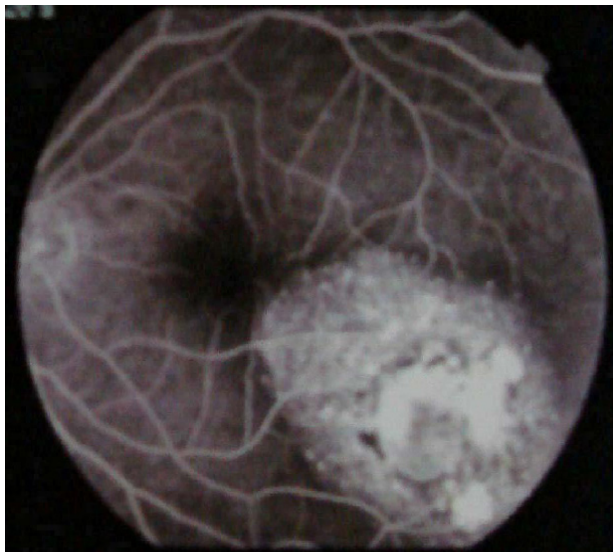

Figure 1- Retinography demonstrates metastases involving the choroids

Discussion

Despite the fact that the male urethra is longer and more complex, primary carcinoma is the only shared urinary tract malignancy more prevalent in women. The disease often appears to be associated with chronic irritation, urinary tract infections and urethral diverticula and the age at diagnosis is primarily between 50 and 79 years.⁷⁻⁸ According to some series of cases (Table 1), the commonest presenting symptoms are hematuria, irritation, dysuria, urinary retention and urethral incontinence.^{1-2,4-5,7,9}

Distant urethral carcinoma metastasis is a very rare event. However, 30% to 50% of these patients ultimately die of distant metastasis in the lungs, liver, bone and brain.^{1,9-11} We did not find any report case of urethral carcinoma metastatic to eyes in the literature. Physical examination, chest x-ray, bone scan, liver scan and computed tomography are used to identify distant metastases. Regional lymph node involvement is most

Table 1- Clinical symptoms and findings at presentation of women with primary urethral carcinoma in series of cases.

Reference	n	Symptoms
Meis et al. ²	22	Bleeding/hematuria (45%), obstruction (41%), frequency of urination (18%), dysuria (14%), incontinence (14%)
Mayer et al. ⁵	21	Hematuria (48%) irritative voiding symptoms (33%) urinary retention (33%) dysuria (24%) urethral bleeding (10%), perineal pain (10%)
Ali et al. ⁷	14	Bleeding (85%) urinary frequency (56%) pain (42%) dysuria (35%) urinary incontinence (28%)
Grigsby. ⁴	44	Bleeding (61%) obstructive symptoms (32%) dysuria (30%) pelvic pain (11%) urinary tract infection (5%)
Milosevic et al. ⁹	34	Hematuria (58%) urinary frequency (55%) dysuria (42%) urethral obstruction (39%) local pain (24%), urinary incontinence (10%)
DiMarco et al. ¹	53	Irritative or obstructive voiding (51%), gross hematuria (22%) meatal or vaginal mass (34%) vaginal/perineal spotting (10%)

frequent and also is associated with worst prognostic – positive lymph nodes on pathology were predictive of both cancer recurrence and survival.^{1,5}

Meis et al.² found 55% patients with metastases to abdominal/pelvic lymph nodes, 18% with pulmonary involvement and 9% with liver metastases and Grigsby⁴ found metastases to the lungs in 4,5%. Mirzayan et al.¹⁰ documented the first case of a distant bony metastasis in a patient with urethral adenocarcinoma and reviewed 12 reports about this uncommon condition. Urethral carcinoma metastasis to bone should be suspected in patients with a known primary who present with localized pain and palpable masses if the bone is superficial.

Malignant disease metastatic to the eye is a common entity afflicting patients with cancer. Breast carcinoma is the most common carcinoma responsible for ocular metastases, followed by lung cancer and adenocarcinoma of unknown primary site. Most intraocular metastases involve the choroids. The diagnosis should be suspected in patient with history of carcinoma and a decreased visual acuity or any other visual symptom.¹²⁻¹³ The typical presentation is a homogeneous creamy yellow choroidal lesion, which is often complicated by secondary retinal detachment. The differential diagnosis with other ocular lesions can be made by clinical evaluation, including a previous cancer history, ophthalmoscopic examination, ultrasonography, computed tomography and fluorescein angiography. Fine-needle aspiration biopsy is only used in patients with no detectable primary or other metastatic cancer.¹³⁻¹⁴ In this case report, the patient had presented only primary adenocarcinoma of urethra, so we can state that the choroidal metastasis was from this cancer.

Female urethral cancers are aggressive with poor 5 and 10-year survival and high local recurrence rates.¹ The prognosis has been reported to correlate with clinical stage of disease. The series reviewed confirmed the importance of the tumor location: distal lesions were more frequent on earlier clinical stages when diagnosed and had an overall better prognosis than proximal lesions that were diagnosed at more advanced stages.^{2-4,6-8,15}

DiMarco et al. showed tumor stage as a strong predictor of local failure.¹ According to Grigsby,⁴ tumor size and histology (adenocarcinoma fared poorly) are independent prognostic factors, while Meis et al.² found no relationship between tumor size and prognosis in their series. Ali et al.⁷ and Garden et al.¹⁵ demonstrated that the histologic types do not influence the outcome

of urethral cancer.

For patients with choroidal metastases, there are many treatment options too, as such chemotherapy, external beam radiation, plaque radiation, hormone therapy, resection, observation and combination therapy. The choice of which depends on many factors, including the patient's systemic state, the presence of visual symptoms, tumor activity, tumor size and location, primary site, and whether the patient is currently receiving chemotherapy.¹³⁻¹⁴

References

1. DiMarco DS, DiMarco CS, Zincke H, Webb MJ, Keeney GL, Bass S, et al. Surgical treatment for local control of female urethral carcinoma. *Urol Oncol* 2004;22:404-9.
2. Meis JM, Ayala AG, Johnson DE. Adenocarcinoma of the urethra in women. A clinicopathologic study. *Cancer* 1987;60:1038-52.
3. Gheiler EL, Tefilli MV, Tiguert R, de Oliveira JG, Pontes JE, Word DP Jr. Management of primary urethral cancer. *Urology* 1998;52:487-93.
4. Grigsby PW. Carcinoma of the urethra in women. *Int J Radiat Oncol Biol Phys* 1998;41:535-41.
5. Mayer R, Fowler JE Jr, Clayton M. Localized urethral cancer in women. *Cancer* 1987;60:1548-51.
6. Feltes Ochoa JA, Blanco Carballo O, Sánchez Angel T, Villacampa Aubá F, Conde Gallego E. Adenocarcinoma de uretra femenina: presentación de dos casos y revisión de la literature. *Arch Esp Urol* 2005;50:677-82.
7. Moinuddin Ali M, Klein FA, Hazra TA. Primary female urethral carcinoma. A retrospective comparison of different treatment techniques. *Cancer* 1988;62:54-7.
8. Tanaka H, Masuda H, Komai Y, Yokoyama M, Iwai A, Numao N, et al. Primary adenocarcinoma of the female urethra treated by multimodal therapy [abstract]. *Hinyokika Kiyo* 2009;55:43-6.
9. Milosevic MF, Warde PR, Banerjee D, Gospodarowicz MK, McLean M, Catton PA, et al. Urethral carcinoma in women: results of treatment with primary radiotherapy. *Radiother Oncol* 2000;56:29-35.
10. Mirzayan R, Freedman EL, Kelly CM, Seeger LL, Eckardt JJ. Urethral carcinoma metastatic to bone: a case report and literature review. *Gynecol Oncol* 1996;63:127-32.
11. Maekawa S, Hishima T, Yamada Y, Ichikawa H, Natsui S, Shinohara M. A case of primary urethral adenocarcinoma accompanied by vaginal wall infiltration in which the CA19-9 level was very high [abstract]. *Hinyokika Kiyo* 2009;55:513-6.
12. Raymond E, Walter S, Goldwasser F, Espie M, Cuvier C, Extra JM, Marty M. Métastases oculaires: revue de la littérature à propos de quatre observations. *Rev Med Interne* 1994;15:318-24.
13. Chong JT, Mick A. Choroidal metastasis. case reports and review of the literature. *Optometry* 2005;76:293-301.
14. Rosset A, Zografos L, Coucke P, Monney M, Mirimanoff RO. Radiotherapy of choroidal metastases. *Radiother Oncol* 1998;46:263-8.
15. Garden AS, Zagars GK, Delclos L. Primary carcinoma of the female urethra: Results of radiation therapy. *Cancer* 1993;71:3102-8.

Submitted: 17/04/2010

Aproved: 06/05/2010

Plubished: 17/09/2010